Appendix 1 (as supplied by the authors)

Pre-discharge echocardiogram. A) Parasternal long axis view showing dilated left atrium and left ventricle. Interventricular septum is thin and echo-dense (arrow), left ventricle thrombus not seen; B: right ventricle thrombus not seen; C: Apical 4 chamber view showing dilated left atrium, left ventricle and no left ventricle thrombus, interventricular septum is thin and echo-dense (arrow); D: Apical 2 chamber view showing dilated left ventricle and no thrombus. Note: LA = left atrium, LV = left ventricle, RV = right ventricle.

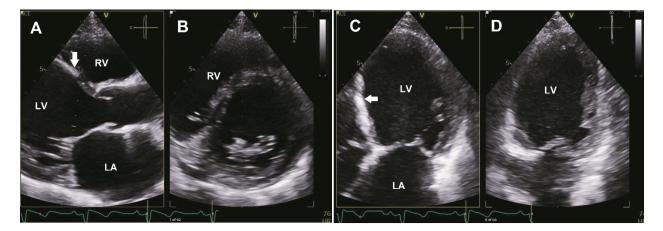

Appendix to: Agarwal S, Al Hashimi H, Agarwal SK, et al. Possible association between myocardial infarction with nonobstructed coronary arteries and SARS-Co-V-2 infection. *CMAJ* 2020. doi: 10.1503/cmaj.202106

Copyright © 2020 The Author(s) or their employer(s). To receive this resource in an accessible format, please contact us at cmajgroup@cmaj.ca.