APPENDIX 1 (as supplied by the author): Histopathology showing thrombi filled with fibrin and erythrocytes and the absence of vasculitis in the dermis (magnification x 200 and x 400).

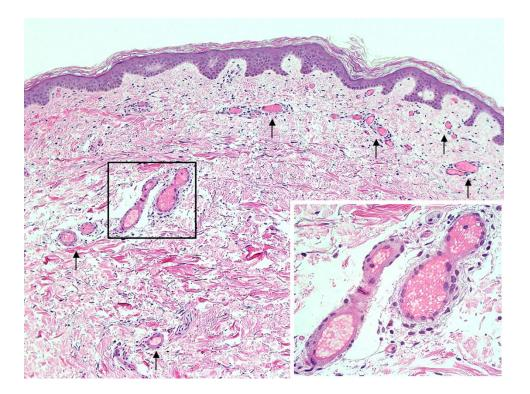

Appendix to: Shiiya C, Ota, M. Cold agglutinin disease presenting as livedo racemosa. CMAJ2017. doi: 10.1503/cmaj.161407.