

Appendix 1: Erythematous lips, with oral ulcers covered with whitish exudates, in a 35-year-old man. Other symptoms included fever, bilateral conjunctivitis and mild discomfort while urinating.



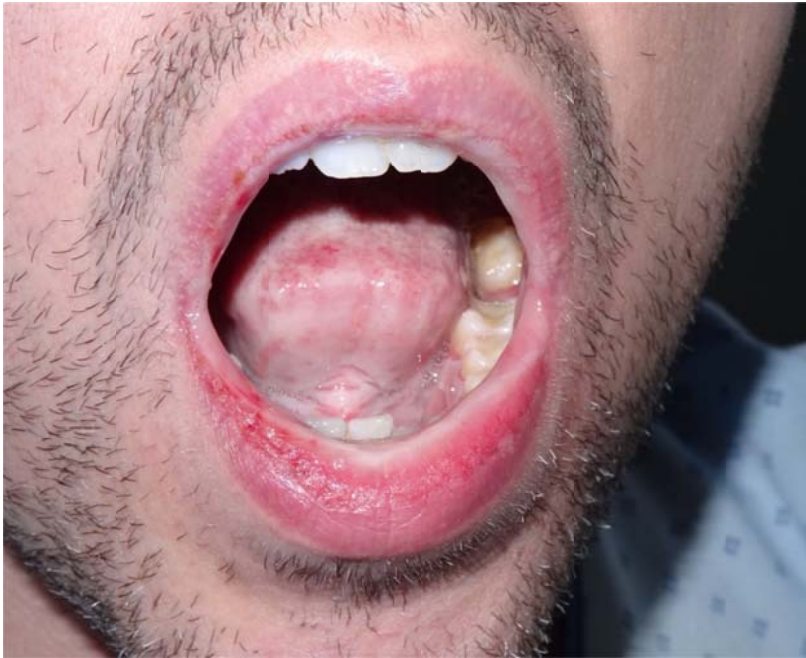

Appendix to: Alcántara-Reifs CM, Vélez García-Nieto A. *Mycoplasma pneumoniae*-associated mucositis. *CMAJ* 2016. DOI:10.1503/cmaj.151017.

Copyright © 2016 The Author(s) or their employer(s).
To receive this resource in an accessible format, please contact us at cmajgroup@cmaj.ca.