Appendix 1 (as supplied by the authors): Tissue samples from a biopsy of a breast mass from a 56-year old man. (A) Micrograph stained with Grocott's methenamine silver stain (400 × magnification) showing single budding yeast forms (arrow). The budding pattern throughout the slide could not be definitively characterized as either broad or narrow based. (B) Micrograph stained with periodic acid – Schiff (PAS) stain (600 × magnification) showing one broad-based budding yeast form with a doubly refractile cell wall (arrow).

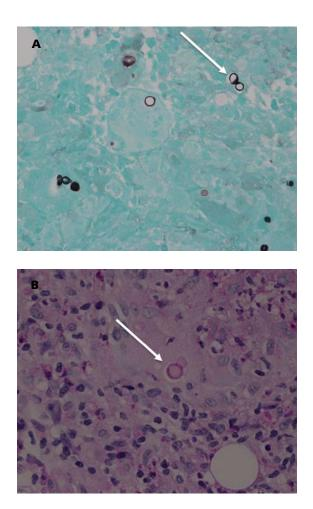

Appendix to: MacFadden DR, Gold WL, Richardson SE, Bunce PE. A breast mass in a 56-year-old man. CMAJ 2011. DOI:10.1503/cmaj110953. Copyright © 2011 Canadian Medical Association or its licensors