Appendix 1: Axial *T*₂-weighted fat-saturated magnetic resonance images of the thighs showing peripheral muscle edema as increased signal (white arrows) and deep fascial edema (black arrows).

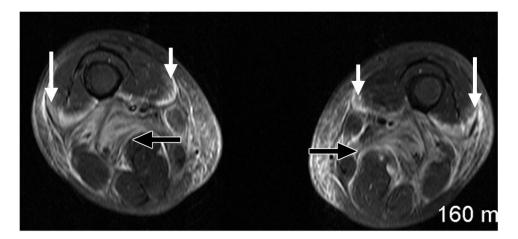

Appendix to: Smith A, Di Primio G, Humphrey-Murto S. Scurvy in the developed world. *CMAJ* 2011. DOI:10.1503/cmaj.091938. Copyright © 2011, Canadian Medical Association or its licensors