

Appendix 1



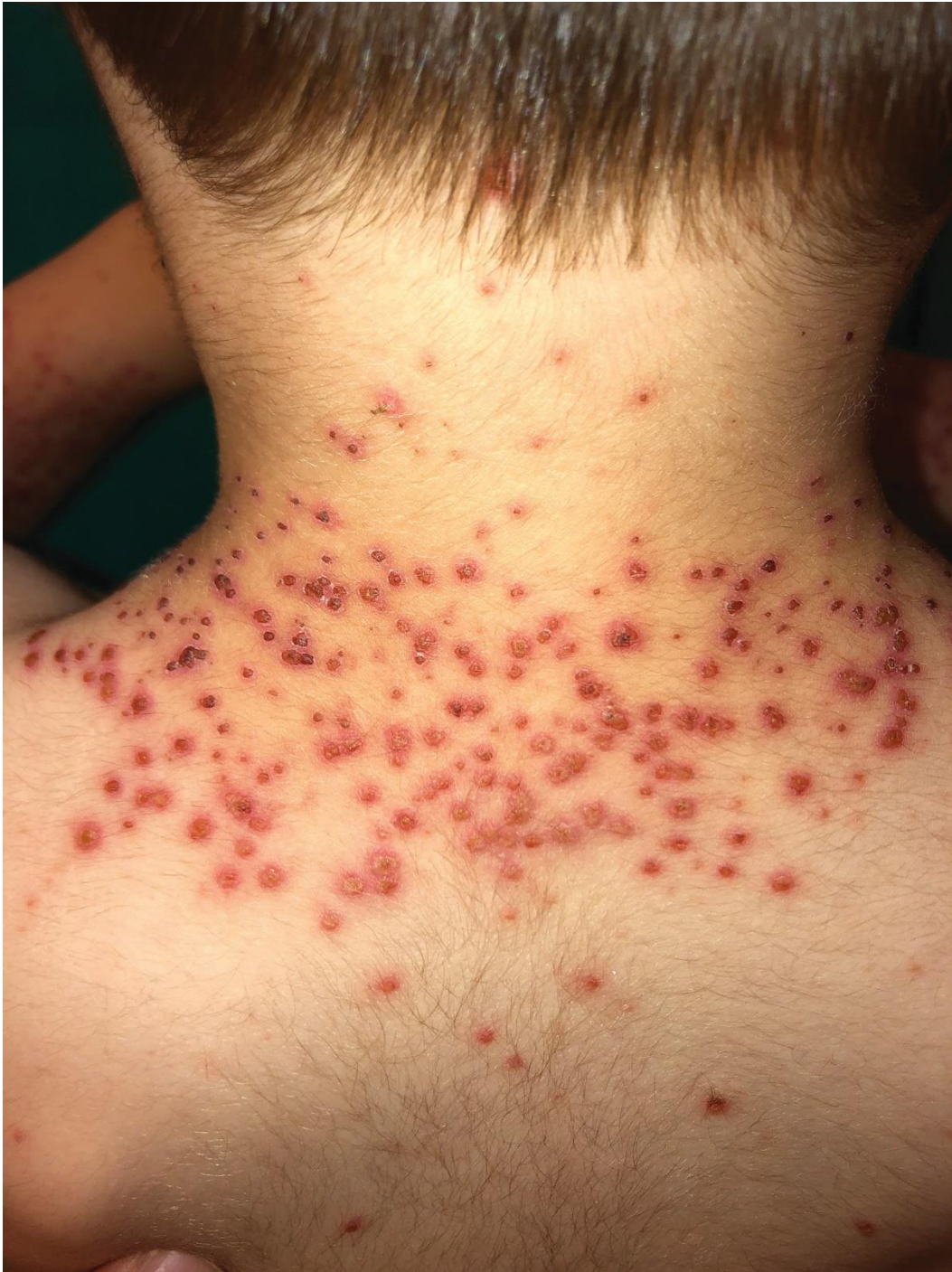

Umbilicated vesicles and crusts, 2–3 mm in size, on the back of a 3-year-old boy with chickenpox.