

Appendix 1 (as submitted by the author): Supplementary Figure 1



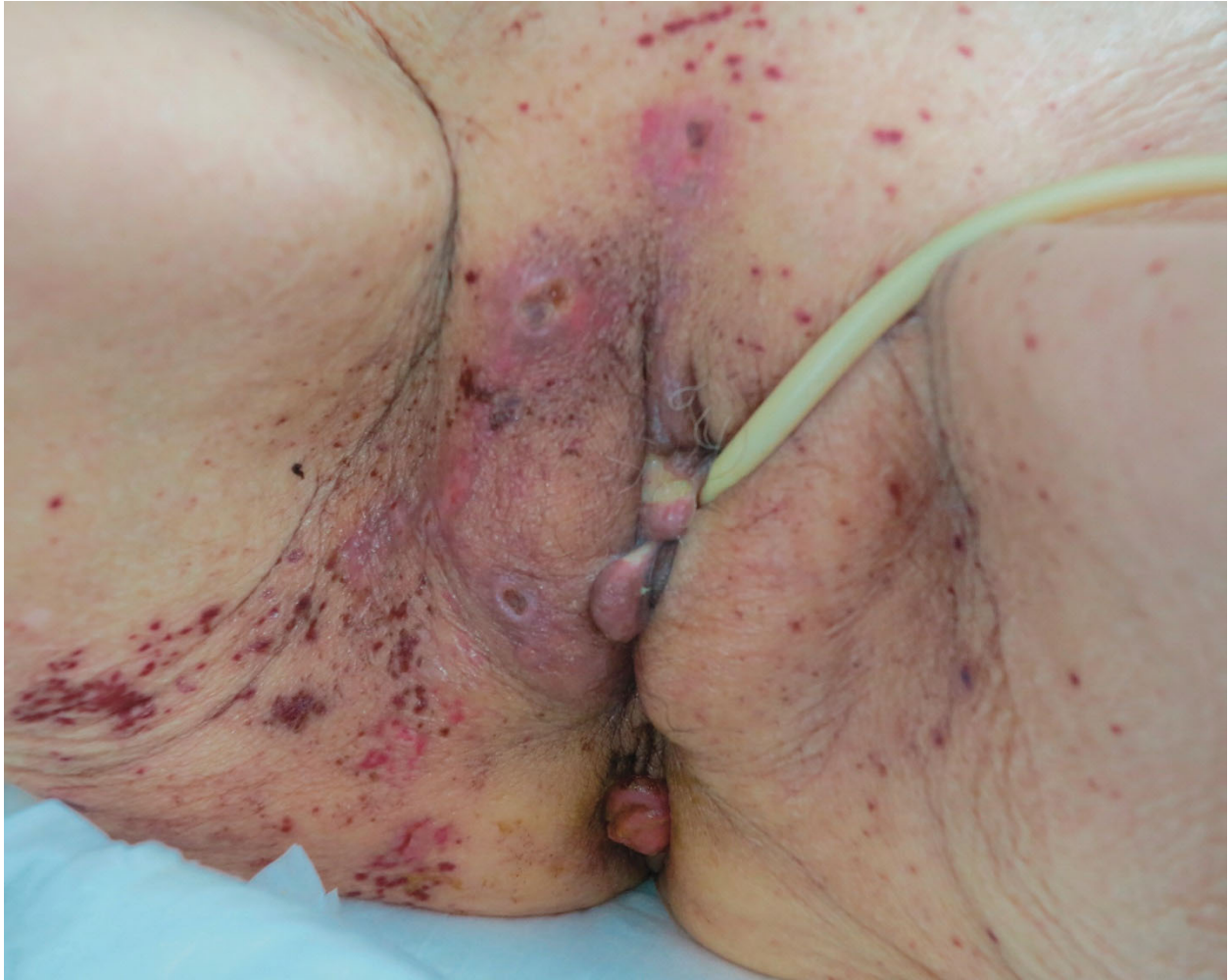

Supplementary Figure. Erythemas with scabs in the right buttock and the right external genitalia.