

Appendix 1: Resolution of vesicles with desquamation in a 57-year-old man with dyshidrotic eczema following intravenous immunoglobulin for chronic inflammatory demyelinating polyneuropathy.



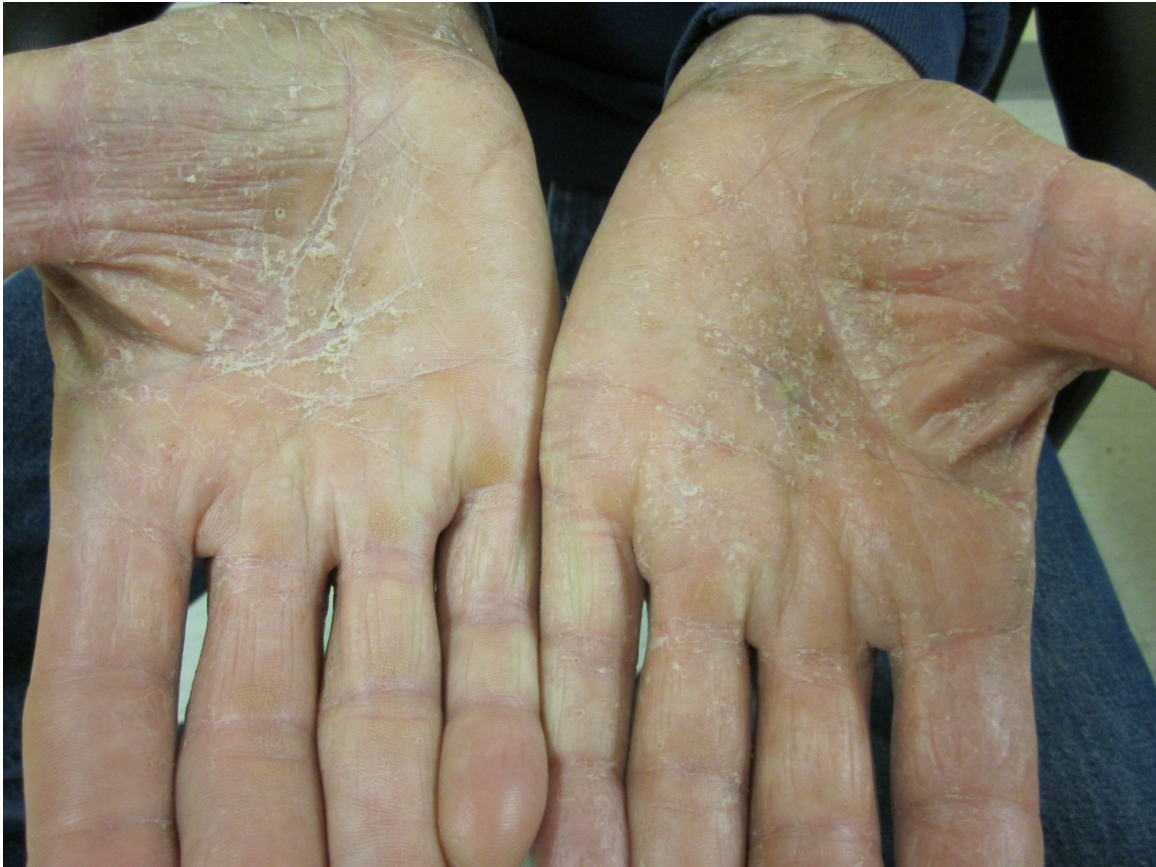

Appendix to: Lee KC, Ladizinski B. Dyshidrotic eczema following intravenous immunoglobulin treatment.

CMAJ 2012. DOI: 10.1503/cmaj.121036.

Copyright © 2013 The Author(s) or their employer(s).

To receive this resource in an accessible format, please contact us at cmajgroup@cmaj.ca.