

Appendix 1 (as submitted by the authors): Supplementary Figures



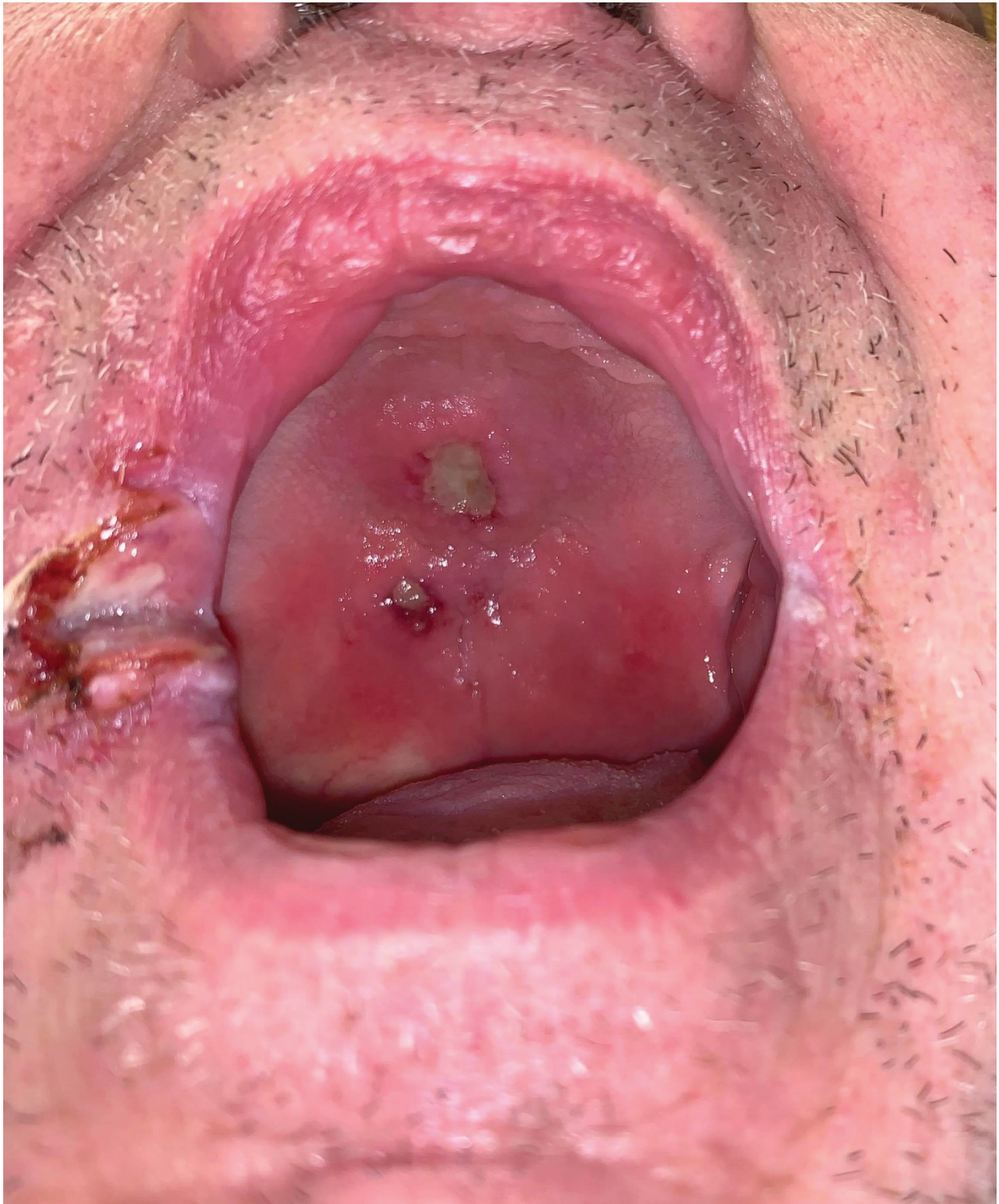

Supplementary Figure 1: Two ulcers with erythematous infiltrated borders on the hard palate with an erythematous inflammatory background.

Appendix to: Lemieux A, Belisle A, Luong M-L. Ulcerated nodule in a 50-year old man who underwent lung transplantation. *CMAJ* 2020.
doi: 10.1503/cmaj.191540. Copyright © 2020 The Author(s) or their employer(s).

To receive this resource in an accessible format, please contact us at cmajgroup@cmaj.ca.



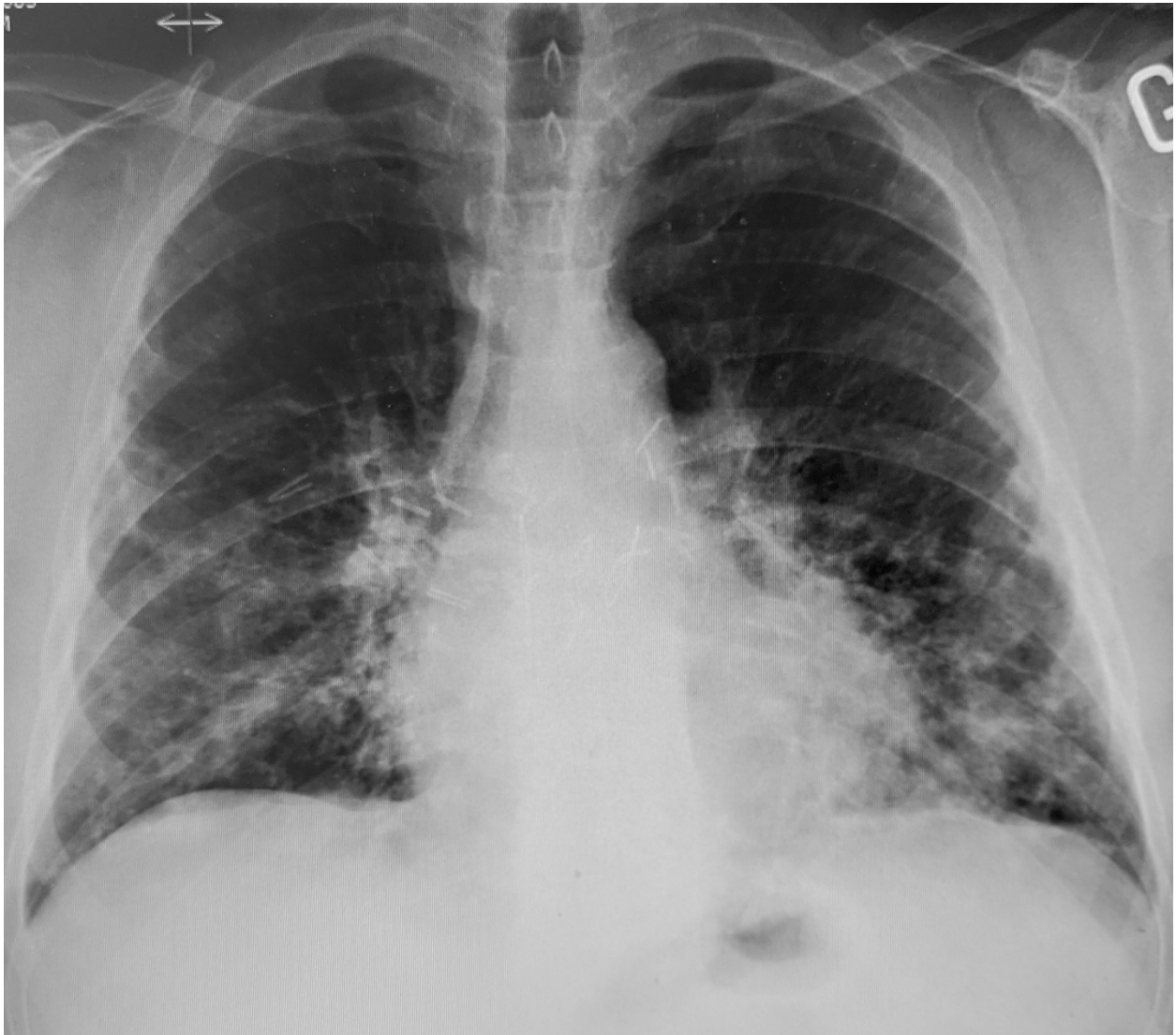

Supplementary Figure 2: Diffuse bilateral micronodular infiltrates predominating in the middle and lower lobes of the lungs.