Appendix 1

Computed tomography scan of the chest of a 10-year-old girl with eosinophilic granulomatosis with polyangiitis, showing 5-mm ground glass opacities.

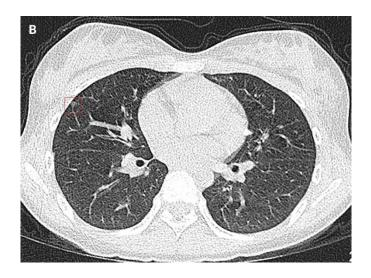

Appendix to: Linxue H, Yujie M. Eosinophilic granulomatosis with polyangiitis in a 10-year-old girl. *CMAJ* 2019. doi: 10.1503/cmaj.190247. Copyright © 2019 The Author(s) or their employer(s). To receive this resource in an accessible format, please contact us at cmajgroup@cmaj.ca.